# **stryker**



# The Collagen Meniscus **Implant**

Surgical Technique

# Collagen Meniscus Implant (CMI) for repair of the medial meniscus

For warnings and precautions refer to the CMI package insert

#### **Intended Use**

The Stryker CMI collagen meniscus implant is intended for use in surgical procedures for the reinforcement and repair of soft tissue injuries of the medial meniscus. In repairing and reinforcing medial meniscal defects, the patient must have an intact meniscal rim and anterior and posterior horns for attachment of the mesh. In addition, the surgically prepared site for the CMI implant must extend at least into the red/white zone of the meniscus to provide sufficient vascularization.

The CMI implant reinforces soft tissue and provides a resorbable scaffold that is replaced by the patient's own soft tissue. The CMI implant is not a prosthetic device and is not intended to replace normal body structure.

The CMI implant is supplied sterile and is intended for single use.

### **Contraindications**

- Use in patients allergic to bovine derived products or who have a history of multiple severe allergies, allergies to animal derived products, or an overly sensitized immune system.
- Patients who are unwilling or unable to follow the post-operative rehabilitation program.
- Patients with systemic or local infection.
- Evidence of osteonecrosis in the targeted area.
- Patients with medical history of severe degenerative osteoarthritis.
- Patients without an intact meniscal rim and anterior and posterior horns.



# **Overview of implants & instruments**

# Collagen Meniscus Implant (CMI)





### Instruments



CMI Mesuring Device Measuring Cannula | Part No. 4608 Measuring Rod | Part No. 4603

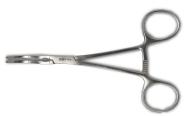

CMI Delivery Clamp Part No. 4610

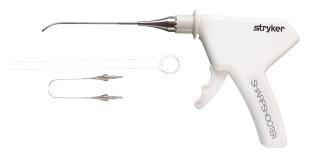

## SharpShooter Tissue Repair System

SharpShooter Handle | Part No. 4700 SharpShooter Cannula Set | Part No. 4750 - 4755 SharpShooter Surgical Suture 2-0 braided polyester | Part No. 4701 SharpShooter Surgical Suture 2-0 UHMWPE | Part No. 4754

# The following additional instruments generally used for arthroscopic meniscus repair are recommended for the CMI procedure:

- Straight duckbill and angled punches for preparation of the implant bed
- Microfracturing awls for perforation of the meniscal rim
- Meniscus rasp for roughening of the meniscus rim and synovium
- Blunt probe (e.g. trocar or obturator) for positioning of the implant within the defect
- All-inside meniscus suturing system with nonresorbable sutures for fixation of the implant
- Inside-out (e.g. Stryker Sports Medicine's SharpShooter Tissue Repair System) suturing system with nonresorbable sutures for fixation of the implant (e.g. 2-0 U.S.P braided polyester or 2-0 High Strength UMWPE Sutures)

# Surgical procedure overview

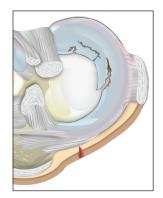

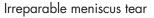

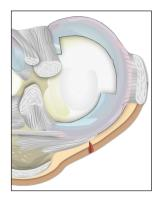

Prepared defect site

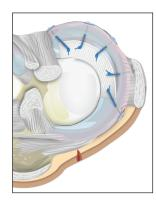

CMI sutured in place

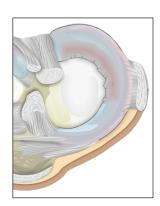

New meniscus-like tissue

# Combination of CMI implant with other surgical procedures:

#### **ACL** Reconstruction

ACL reconstruction can be performed concurrently with a CMI implantation. Typically, the native ACL remnants are debrided and the tibial and femoral tunnels are drilled. After preparing the joint to receive the ACL graft, the meniscus is prepared for CMI implantation. The CMI implant is inserted and sutured to the meniscal rim. Once the CMI is implanted and secured, insertion of the ACL graft and completion of the ACL reconstruction can be accomplished.

## **Knee Realignment**

If there is any angular deformity of the involved knee, it should be corrected before or at least concurrently with the CMI implantation. If doing the procedures concurrently, the type of osteotomy might influence the order in which the combined procedures are performed. Typically, in case of an opening-wedge HTO, the CMI device is implanted after the HTO. In case of a closing-wedge HTO, the CMI device is usually implanted first and then the HTO is performed. Consideration must be given to the CMI-specific rehabilitation protocol.

# **Chondral Resurfacing**

For the combination of chondral resurfacing procedures (such as microfracture, osteochondral transplantation or autologous chondrocyte implantation), little documented clinical data are currently available. However, the limited clinical experience that is available suggests that staging the two procedures by doing the chondral resurfacing first and implanting the CMI device later may help preserve the CMI implant.

# Surgical technique

## 1. Patient positioning & surgical exposure

- Position the patient supine
- Flex the knee to 90°. Fig. 1
- Both portals are placed distal to the pole of the patella at the soft spot
- Anterolateral portal placed 1-2 cm lateral to the patella tendon
- Anteromedial portal placed 1-2 cm medial to the patella tendon
- During the procedure, accessory portals may be needed for better arthroscopic visualization or joint access.

## 2. Preparation of the meniscus

- Use of appropriate arthroscopic handheld baskets and punches will result in a full thickness meniscus defect with all flaps, loose or degenerative tissue removed. Fig. 2A
- The meniscus rim should be kept intact over the entire length of the meniscus.
- The anterior and posterior edges of the defect should be trimmed square (radially). Fig. 2B
- The prepared defect site should maintain a uniform width of the meniscus rim and extend into the red/white or red/red zone.

#### Caution

- Insufficient fixation strength at the posterior horn attachment and along the meniscal rim may lead to CMI instability and hamper meniscal repair.
- Important that the remaining meniscal tissue at the posterior horn attachment and along the meniscal rim be able to accept and support stable suture fixation.
- In cases where the meniscal rim extends only to the red/white zone, create puncture holes, with a microfracture awl or similar instrument through the rim and into the red/red zone. Fig. 2C

# 3. Preparation of the meniscus

After the defect is trimmed and prepared, measure the total length of the defect by using the Measuring Cannula and Measuring Rod.

- Insert the Measuring Rod into the Measuring Device cannula
- Insert the Measuring Device assembly into the knee joint through the ipsilateral portal
- Begin measuring from the posterior aspect of the meniscal defect and then following the defect circumference. Note the arc length. Fig. 3

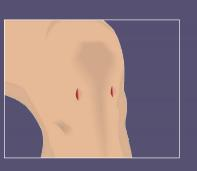

Fig. 1

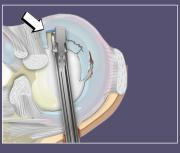

Fig. 2A

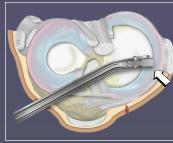

ig. 2B

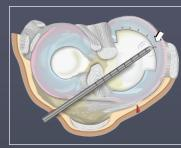

Fig. 2C

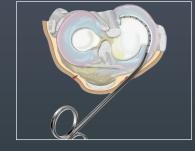

ig. 3

# Surgical technique

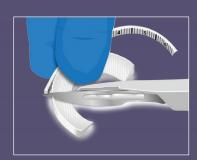

Fig.

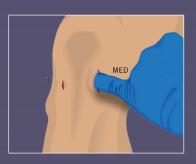

Fig. 5A

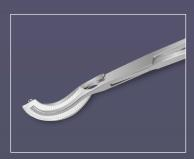

ia. 5B

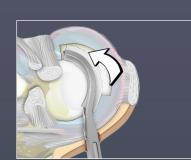

4. Sizing the CMI implant should

CAUTION: The CMI Implant should be kept dry while trimming to correct size.

- · Remove the CMI from its sterile package
- Measure along the outer rim of the CMI Implant. Fig. 4
- The required CMI length is 10% longer than the measured defect length
- Cut the dry CMI to the measured length with a No. 10 blade.

## 5. Preparing to deliver the CMI into the knee

- Enlarge the medial portal with a vertical cut to approximately 3cm (enough to accommodate a fingertip). Enlarging the portal with the fifth finger helps to create an open path so that the CMI is less likely to get caught on tissue during insertion into the capsule and potentially damage the implant. Fig. 5A
- Place the dry and trimmed CMI implant into the Delivery Clamp and gently close the instrument jaws. Fig. 5B

#### Caution

- It is important to place as much of the CMI within the clamp as possible to prevent implant damage during insertion.
- If significant resistance is met when inserting through the portal, remove the Delivery Clamp and implant. Enlarge and clear the path into the knee joint and reinsert the CMI as described above.

# 6. Placing the CMI into the defect

Under direct arthroscopic visualization:

- While using a threading motion, insert the Delivery Clamp with the CMI through the enlarged medial portal.
- Advance the Delivery Clamp aiming the CMI into the posterior aspect of the defect. Fig. 6
- Open the jaws of the Delivery Clamp to release the CMI implant.
- Remove the Delivery Clamp from the knee.

#### Caution

- It may be necessary to re-grip, reposition and release the CMI several times to properly place the CMI into the defect.
- A blunt probe may be advantageous in carefully manipulating the CMI into position.
- In the case of a very tight medial compartment, it may be helpful to perform a partial release of the deep fibers of the medial collateral ligament.

# Surgical technique

## 7. Suturing the CMI implant to the meniscal rim

Fixation of the CMI implant to the rim is accomplished by utilizing meniscal repair suturing methods.

### 8. Meniscus suturing tips

CAUTION: It is important not to over tighten sutures as it may cause damage to the CMI implant.

- The anterior and posterior ends of the CMI are fixed using horizontal sutures.
- Vertical mattress sutures are used throughout the remainder of the CMI implant.
- Suturing begins at the posterior aspect.

### All-Inside Technique

• Clinical experience has demonstrated that curved needle systems are the most appropriate for fixation of the CMI.

#### **All-Inside Suturing:**

- The curved delivery needle is aimed to enter mid-width of the CMI implant with the inner curve of the needle pointed towards the posterior horn. Fig. 7A
- The needle tip is then advanced and penetrates the full thickness of the CMI implant and the meniscus rim.
- When the needle tip penetrates the meniscus rim, the first anchoring device is deployed.
- Once deployed, the needle is withdrawn and the second anchoring device is deployed about 10mm from the first in the same fashion.

CAUTION: The distance between all-inside stitches should 10-15mm. Therefore, for a CMI implant size of 4-5cm, 4-5 complete stitches are required.

- Once both anchors are deployed, the suture stitch is tightened via its sliding knot.
- The oblique angle of the curved needle will allow the suture anchoring system to pull the CMI snugly into the prepared corner of the posterior horn.
- A knot pusher or probe tip should be used when advancing the knot and cinching it down as it acts as a pulley, thereby relieving tension force across the CMI implant.
- Once the stitch is knotted, the suture is cut leaving a 2-3mm suture tail.
- The second stitch, and those after, are vertical suture stitches and placed from posterior to anterior. Fig. 7B

CAUTION: Anterior Horn Fixation

The all-inside technique may be difficult to use in the very anterior of the meniscus, therefore an inside-out stitch is placed with the knot tied over the knee capsule through a small skin incision. Fig. 7C

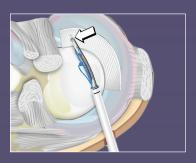

Fig. 7A

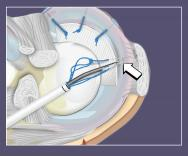

Fig. 7B

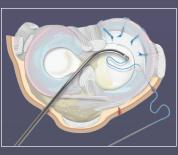

Fig. 7C

# Surgical technique

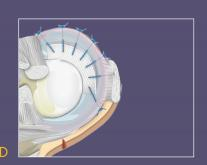

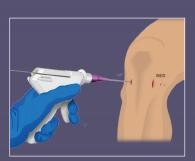

ig. 7E

### Inside-Out Technique

- Clinical experience has demonstrated the following differences with the all-inside technique:
- A greater number of sutures can be used in suturing the CMI implant to the meniscal rim due to the smaller diameter of meniscus repair needles and correspondingly smaller puncture holes through the CMI implant (versus the all-inside delivery needles). Fig. 7D

NOTE: The distance between inside-out placed stitches can be 5mm (versus 10-15mm with all-inside). Therefore, 8-10 stiches can be placed in a CMI implant size of 4-5cm.

- The overall cost of an inside-out suturing procedure is much less than the all-inside systems.
- Please refer to Stryker Sports Medicine's SharpShooter Technique Guide for inside-out technique instructions.
  Fig. 7E
- A knot pusher or probe tip should be used when advancing the knot and cinching it down as it acts as a pulley, thereby relieving tension force across the CMI implant.
- Once the stitch is knotted, the suture is cut leaving a 2-3mm suture tail.
- The second stitch, and those after, are vertical suture stitches and placed from posterior to anterior. Fig. 7B

#### Hybrid Technique

• A growing cost efficient suturing technique is the hybrid technique. Typically, the hybrid method would employ an allinside device for use in the posterior aspect of the meniscus followed by inside-out suturing through the remaining length of the CMI implant (ending at the anterior aspect).

## 9. Inspecting the sutured CMI

• Once sutured in place, use a probe to perform a final check on the stability of the meniscus-CMI repair construct.

NOTE: Intracondylar Notch Microfracture Following adequate inspection of the implanted CMI, 3 to 4 microfracture holes can be made into the intercondylar notch (away from articular cartilage) to encourage marrow bleeding. (If a concomitant ACL reconstruction is performed, this step is not necessary).

# 10. After surgery

- If a drain is used, it should not be placed on suction
- It is essential for the CMI patient to follow the specific postoperative rehabilitation protocol. While the rehabilitation protocol is more rigorous than the one following partial meniscectomy, it is similar to the protocols used after a meniscus repair procedure.

# The CMI postoperative rehabilitation protocol

# Week 1 - 4

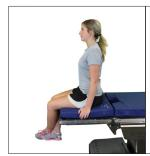

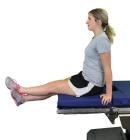

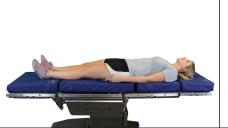

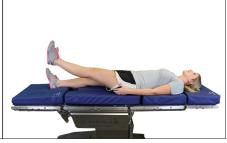

#### **Motion**

Only passive motion exercises on CPM machine or motion exercises using the well leg to support the operated leg.

Range of motion: 0 to  $60^{\circ}$ .

## Weight-bearing

Week One:

No weight should be placed on the affected leg when ambulating with crutches.

Week Two:

Partial weight bearing of up to 30% of body weight may be placed on the affected leg when ambulating with crutches.

Week Three through Four:

Gradual increase of partial weight bearing from 30 to 50% of body weight on affected leg when ambulating with crutches.

## **Strengthening**

Exercises in horizontal position.

# Week 5 – 6

#### Motion

Passive motion exercises on CPM machine or motion exercises using the well leg to support the operated leg.

Range of motion: 0 to 90°.

# **Weight-bearing**

Gradual increase of partial weight bearing from 50 to 90% of body weight on affected leg when ambulating with crutches.

### **Strengthening**

Exercises in horizontal position.

# The CMI postoperative rehabilitation protocol

# Week 7 – 8

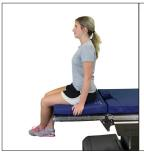

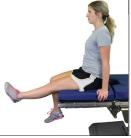

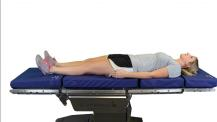

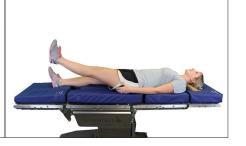

## Motion

Begin active motion exercises and gradually increase to full range of motion as tolerated.

# **Weight-bearing**

Increase to full weight bearing on the affected leg while ambulating with crutches. As soon as patient is able to walk without a limp, the crutches can be discarded.

# **Strengthening**

Exercises in horizontal position, short arc quadriceps extension exercise, cycling (home trainer) without resistance.

# Week 9 – Month 4

### Motion

Unrestricted full range of motion.

## Weight-bearing

Full unrestricted weight-bearing.

# **Strengthening**

Cycling (home trainer) with increased resistance, Shallow knee bends, Water exercise (optional).





# Month 5 – Month 6

# **Strengthening**

Exercises with elastic resistance cord.

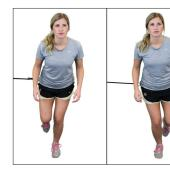

# **Notes**

5670 Greenwood Plaza Blvd. Ste. 200 Greenwood Village, CO 80111 t: 201 831 5000 www.stryker.com www.sportsmedicine.stryker.com

A surgeon must always rely on his or her own professional clinical judgment when deciding whether to us a particular product when treating a particular patient. Stryker does not dispense medical advice and recommends that surgeons be trained in the use of any particular product before using it is surgery.

The information presented is intended to demonstrate the breadth of Stryker product offerings. A surgeon must always refer to the package insert, product label and/or instructions for use before using any Stryker product. Products may not be available in all markets because product availability is subject to the regulatory and/or medical practices in individual markets. Please contact your Stryker representative if you have questions about the availability of Stryker products in your area.

Stryker Corporation or its divisions or other corporate affiliated entities own, use or have applied for the following trademarks or service marks; CMI, SharpShooter, Stryker. All other trademarks are trademarks of their respective owners or holders.

1000902213 Rev A Copyright © 2016 Stryker Printed in USA